Available online at [www.sciencedirect.com](http://www.sciencedirect.com)

SciVerse ScienceDirect

journal homepage: [www.e-jmii.com](http://www.e-jmii.com)



## CASE REPORT

# Fulminant *Aeromonas hydrophila* infection during acute lymphoblastic leukemia treatment

Vassilios Papadakis<sup>a</sup>, Nikolaos Poniros<sup>b</sup>, Karerina Katsibardi<sup>a,\*</sup>,  
Athina-Eleni Charissiadou<sup>c</sup>, John Anastasopoulos<sup>d</sup>,  
Sophia Polychronopoulou<sup>a</sup>

<sup>a</sup> Department of Pediatric Hematology- Oncology "Aghia Sophia" Children's Hospital, Athens, Greece

<sup>b</sup> Department of Plastic Surgery "Aghia Sophia" Children's Hospital, Athens, Greece

<sup>c</sup> Department of Microbiology "Aghia Sophia" Children's Hospital, Athens, Greece

<sup>d</sup> Second Department of Orthopedics "Aghia Sophia" Children's Hospital, Athens, Greece

Received 11 March 2010; received in revised form 11 May 2010; accepted 20 July 2010

### KEYWORDS

Acute lymphoblastic  
leukemia;  
*Aeromonas*  
*hydrophila*;  
Fasciitis;  
Febrile neutropenia;  
Gangrene;  
Myonecrosis;  
Septicemia

*Aeromonas hydrophila* septicemia has a fulminant course and it has been usually reported in immunocompromised hosts and rarely among children with leukemia. High morbidity and mortality is associated with *A hydrophila* infections. We describe the case of a child with acute lymphoblastic leukemia who presented with septicemia due to *A hydrophila*. The patient presented with fever and skin discoloration during a febrile neutropenia episode, which rapidly evolved into bacteremia and extensive thigh suppuration, fasciitis, and myonecrosis. Apart from antibiotic treatment, surgical debridement to relieve compartment pressure and prevent further lower extremity compromise was promptly performed. Despite long delays in chemotherapy and an extensive tissue gap, primary closure of the involved area was possible with full cosmetic and functional limb recovery, and the patient has remained in clinical remission for more than 7 years.

Copyright © 2011, Taiwan Society of Microbiology. Published by Elsevier Taiwan LLC. All rights reserved.

## Introduction

*Aeromonas* species are gram-negative, nonsporulating facultative anaerobic rods that produce b-lactamase. The most common species responsible for human infection is *Aeromonas hydrophila*.<sup>1</sup> These pathogens are widely distributed in the aquatic environment (fresh and salt

\* Corresponding author. Department of Pediatric Hematology- Oncology, "Aghia Sophia" Children's Hospital, Thivon & Livadias Ave, Goudi, Athens 11527 Greece.

E-mail address: [katharinakats@hotmail.com](mailto:katharinakats@hotmail.com) (K. Katsibardi).

water) and in chlorinated tap water, including hospital water supplies.

*A. hydrophila* causes soft tissue infections in non-immunocompromised hosts, usually after local trauma, leech therapy, or surgery.<sup>2</sup> Similar complications have been described in patients with neutropenic cancer, mainly after chemotherapy for acute leukemia.<sup>3</sup> *A. hydrophila* aerolysin is a pore-forming toxin that can contribute to cell death and clinical onset of suppuration and myonecrosis, with or without gas formation.<sup>4</sup>

In the present study, we report the case of a child with acute lymphoblastic leukemia (ALL) who developed fulminant septicemia due to *A. hydrophila* infection as the presentation of a febrile episode during neutropenia. The patient presented with gangrenous lesions with necrosis of the skin of the thigh and eventually developed extensive thigh suppuration, fasciitis, and myonecrosis. Immediate antimicrobial administration and prompt surgical intervention resulted in the patient's excellent cosmetic and functional outcome, even in this case of extensive tissue damage.

## Case presentation

A girl 2.5 year of age was diagnosed with ALL. On admission to our unit, she was afebrile and pale, with a good level of consciousness. Initial complete blood count (CBC) revealed white blood cells (WBC),  $20.18 \times 10^9/L$  with 50% L<sub>1</sub> morphology blasts, Hb 4.8 g/dL, Ht 10.0%, and PLT  $101 \times 10^9/L$ . Serum biochemical profile was normal. The patient was found to have CD10 + B-cell ALL, TEL/AML+, so she was assigned to the median risk ALL group and treated according to the ALL-BFM-95 protocol. She responded favorably to 8 days of prednisolone and on day + 15 blasts were not detected by microscopy or flow cytometry.

On the 18th day of treatment, the patient presented with a high fever of 39°C and rigors. Physical examination was normal, apart from a nonspecific hip pain that progressed to the inner left thigh. She had no diarrhea. The CBC revealed very severe neutropenia (absolute neutrophil count,  $<0.1 \times 10^9/L$ , Hb 11.1 g/dL, Ht 33.7% and PLT  $45 \times 10^9/L$ ). A deep violet rash and skin infiltration with a purplish discoloration over the inner thigh was evident, which progressed to a gangrenous lesion with apparent skin necrosis. Hip and thigh plain x-rays did not reveal any bony lesions, but soft tissue gas formation into the inner aspect of the mid and proximal thigh was evident by plain x-rays and computerized tomography (Fig. 1E,1F). Ultrasound and computed tomography of the area showed the similar findings.<sup>11</sup> Technicium bone scan displayed no bone involvement. Piperacillin with tazobactam and amikacin intravenously together with fluconazole PO were commenced immediately. The ALL induction treatment was withheld, with the exception of prednisolone.

The patient's clinical condition deteriorated within the following 2 days; her body temperature was 38.5°C, but she had no signs of septic shock. The blood cultures revealed a gram-negative organism, but *in vitro* sensitivities were not available at this point. The treatment was modified to cefepime, tobramycin, and liposomal amphotericin, since the gangrene was extending apart from the skin and the underlying soft tissues to the vulva (Fig. 1A). In addition, edema and skin discoloration were evident.

The main concern was whether surgical dissection of the extensive necrotic tissue would be the optimal intervention at that point or whether it would create a major tissue deficit and, consequently, difficulty in healing. In the meantime, blood cultures revealed *A. hydrophila*, identified with the API-20E (BioMérieux, France) identification system. Following the Kirby-Bauer methodology and the Clinical Laboratory Standards Institute interpretation criteria, the antibiogram showed sensitivity to ceftazidime, cefotaxime, aztreonam, imipenem, meropenem, cefepime, gentamicin, tobramycin, amikacin, netilmicin, resistance to cephalothin and cotrimoxazole, and intermediate sensitivity to amoxicillin/clavulanic acid and ticarcillin/clavulanic acid. Stool cultures did not reveal any pathogen.

In the meantime, the patient's clinical condition was not improving, and she presented signs of septicemia, tachypnea, hypotension, impaired level of communication, and apparent blood gas abnormalities. Considering her clinical presentation and the major extension of the necrosis to the inner thigh and the muscles, a surgical intervention was decided. The skin, underlying muscles, and the surrounding necrotic soft tissues were removed and careful debridement of the inner aspect of the left thigh was undertaken. Compartment pressure was relieved. This created a skin gap of  $21 \times 11$  cm. The underlying muscles were visible and the area of the vulva on the ipsilateral side was practically detached from the pelvic structures (Fig. 1B).

Additionally, granulocyte colony-stimulating factor was administered for 5 days since the patient was neutropenic. Daily tissue debridement and a local application of Alkanna tinctoria extract ointment were initiated to promote healing. Supportive care included passive and active physical activity in the context of a rehabilitation program.

The patient underwent deeper and more extensive local tissue care under anesthesia three more times. All necrotic muscles, fat, and skin tissues were removed, and an open granulating wound from the underlying structures was evident. The treatment plan was to repair and cover the gap with a homologous skin graft. However, 15 days from the initial surgery it was apparent that suturing the edges posed an acceptable tension to the skin. Thus, we proceeded with suturing of the area, without any graft implantation (Fig. 1C). The patient received cefepime and tobramycin for 22 and 20 days, respectively.

Twenty days following the presentation of *A. hydrophila* infection, the patient was still in clinical and morphological remission. At present, she has completed chemotherapy treatment and she remains in clinical and morphological remission, 75 months after ALL diagnosis. The lower limb has full functionality, without any disfigurement, apart from a well-healed extensive surgical scar (Fig. 1D).

## Discussion

The cure rate for childhood ALL has significantly improved over time, reaching approximately 85%. However, infection-related morbidity and mortality continues to be of great importance in immunocompromised patients, with bacterial pathogens being the most common cause.<sup>5</sup> Bacterial infections were the common cause of morbidity during the induction phase. In a previous study of our



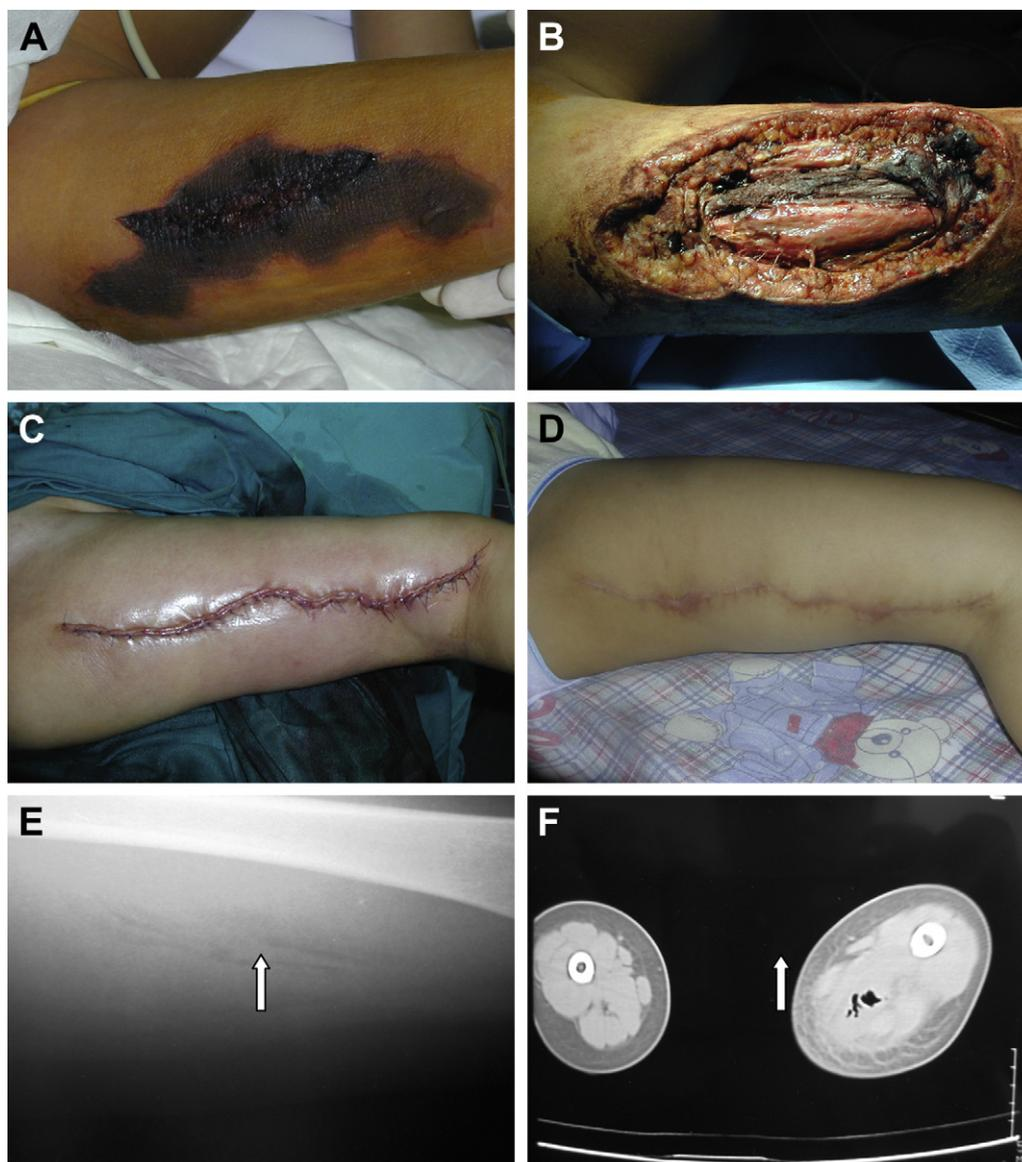

**Figure 1.** The patient's inner left thigh at different time points: A: One day before surgery, B: Five days following surgery, C: Following primary closure and suturing, D: Five months following surgery, E: Plain radiograph with evidence of gas formation within the muscle compartments (arrow), F: Computerized tomography of the left thigh indicating swelling and disruption of the anatomy of the posterior muscular structures with gas present within them (arrow), together with haziness and liquid collections of the subcutaneous fat.

department, however, this was the first we documented an infection due to *A hydrophila* among children with ALL.<sup>5</sup>

The *Aeromonas* species causes infections, such as bacterial gastroenteritis, septicemia, peritonitis, hemolytic-uremic syndrome, and respiratory tract diseases, especially in immunocompromised hosts with malignant or hepatobiliary diseases.<sup>6</sup> The majority of *Aeromonas* bacteremias reported in a series of 143 cases were in patients who were immunocompromised, including 54% patients with cirrhosis and 32% with an underlying malignancy.<sup>4</sup> The status of the immune system plays an important role in inducing disease by this pathogen in the host. The high mortality rate of *Aeromonas* bacteremias is noticeable among immunocompromised hosts, which ranges from 24% to 68%.<sup>4</sup>

The *Aeromonas* species may also cause skin and soft tissue infections, such as cellulitis, fasciitis, and myonecrosis with or without gas formation.<sup>1,2</sup> They have also been involved in cases of osteomyelitis.<sup>7</sup> Septicemia may result from contamination of wounds from fresh water or soil sources.<sup>8</sup>

The most common portals of entry of *A hydrophila* in patients with bacteremia include the gastrointestinal tract and skin lesions resulting from traumatic injury.<sup>1,9</sup> The disintegrated gastrointestinal mucosa resulting from cytotoxic treatment is an important portal of entry in patients with hematologic malignancies. Apart from higher gastrointestinal tract colonization by *Aeromonas*, a subsequently higher risk of diarrhea has been suggested in patients with neutropenia who also have hematologic malignancies.<sup>9</sup> However,

a recent study suggested that *Aeromonas*-associated diarrhea was rare.<sup>10</sup> Our patient presented no diarrhea.

In our patient, there was no evidence of trauma or other mechanical impact in the physical examination. In addition, there was no history of penetrating injury. Thus, it seems more likely that *A hydrophila* had first colonized in the gastrointestinal tract and then caused bacteremia during neutropenia. The infection was then also localized to the soft tissues of the thigh. Lin et al.<sup>10</sup> proposed that the gastrointestinal system might be the source through which the pathogen reaches the circulatory system. Bacterial translocation from the bowel was an important pathogenesis of infection in patients with cirrhosis.

Our patient lives by the coast of an island and the family's diet is rich in fish and homemade cheeses. It is noticeable that she was infected by the pathogen in the summer. *Aeromonas* species are found in fish and other seafood, and they can survive in whey cheeses that are consumed locally.<sup>11</sup> However, the route of transmission cannot be identified in all cases with concurrent underlying disease.<sup>7</sup>

The clinical presentation of skin and soft tissue infections varies in patients with *Aeromonas* sepsis.<sup>2</sup> In immunocompromised hosts, soft tissue infections have been documented even without evidence of local trauma or skin lesion at the initial presentation.<sup>6</sup>

It is also significant that this was a single case of *Aeromonas* infection in our unit and no other case was documented or reported with similar presentation. In addition, *A. hydrophila* was not isolated from the water supplies in our hospital. Thus, it was deduced that this infection was not nosocomial. In the literature, it is reported that approximately one-third of *Aeromonas* infections are nosocomial.<sup>6</sup>

Our patient had a fulminant clinical course, presenting initially with gangrene that progressed to fasciitis and myonecrosis. However, she was treated immediately with broad-spectrum antibiotics, which were modified when the *Aeromonas* infection was documented. Furthermore, the infection was successfully controlled due to the timely surgical intervention. There is full function of the leg, without disfiguring tissue deficits and the final cosmetic result is more than acceptable.

Considering the high rate of opportunistic infections in immunocompromised patients and the lack of specific clinical signs of *Aeromonas* infections, the most active empirical treatment interventions should consist of broad-spectrum antibiotics or a fluoroquinolone combined with gentamicin or amikacin in cases of severe infection.<sup>4,10</sup>

In the present study we reported the case of a child with ALL who developed skin and soft tissue infection due to *A hydrophila*. The patient presented with nonspecific signs of infection, had a nontraumatic skin lesion, and she was neutropenic. The infection was finally well controlled and the patient survived with excellent functionality of the limb. The appropriate antimicrobial administration and the timely surgical debridement of the area proved to be life saving. *Aeromonas* infection must always be included in the differential diagnosis of a gangrene-like tissue damage or a skin lesion in patients with an underlying malignancy.

## References

1. Janda JM, Abbott SL. Evolving concepts regarding the genus *Aeromonas*: an expanding Panorama of species, disease presentations, and unanswered questions. *Clin Infect Dis* 1998; **27**:332–44.
2. Gold WL, Salit IL. *Aeromonas hydrophila* infections of skin and soft tissue: report of 11 cases and review. *Clin Infect Dis* 1993; **16**:69–74.
3. Rolston KV, Zandvliet SE, Rodriguez S, Nguyen HT, Bodey GP. Spectrum of *Aeromonas* and *Plesiomonas* infections in patients with cancer and AIDS. *Experientia* 1991; **47**:437–9.
4. Ko WC, Lee HC, Chuang YC, Liu CC, Wu JJ. Clinical features and therapeutic implications of 104 episodes of monomicrobial *Aeromonas* bacteraemia. *J Infect* 2000; **40**:267–73.
5. Katsimpardi K, Papadakis V, Pangalis A, Parcharidou A, Panagiotou JP, Soutis M, et al. Infections in a pediatric patient cohort with acute lymphoblastic leukemia during the entire course of treatment. *Supp Care Cancer* 2006; **14**:277–84.
6. Lau SM, Peng MY, Chang FY. Outcomes of *Aeromonas* bacteremia in patients with different types of underlying disease. *J Microbiol Immunol Infect* 2000; **33**:241–7.
7. Lee CH, Liu MS, Hsieh SH. *Aeromonas hydrophila* bacteremia presenting as non-traumatic acute osteomyelitis in a cirrhotic patient. *Chang Gung Med J* 2003; **26**:520–4.
8. Tulsidas H, Ong YY, Chan KC. *Aeromonas hydrophila* bacteremia and portal pyaemia. *Singapore Med Case Report J* 2008; **49**:346–8.
9. Sherlock CH, Burdge DR, Smith JA. Does *Aeromonas hydrophila* preferentially colonize the bowels of patients with hematologic malignancies? *Diagn Microbiol Infect Dis* 1987; **7**:63–8.
10. Lamy B, Kodjo A, Laurent F. Prospective nationwide study of *Aeromonas* infections in France. *J Clin Microbiol* 2009; **47**: 1234–47.
11. Papageorgiou DK, Melas DS, Abraham A, Angelidis AS. Growth of *Aeromonas hydrophila* in the whey cheeses Myzithra, Anthotyros, and Manouri during storage at 4 and 12 degrees. *C J Food Prot* 2006; **69**:308–14.